Skull & Mandible

- Xe Sutures
- Xe Bones of the Cranium
- Xe Major Landmarks of the Cranium
- Xe Functions of the Cranium
- Xe Cranial Metrics

Sutures

dense fibrous connective tissue

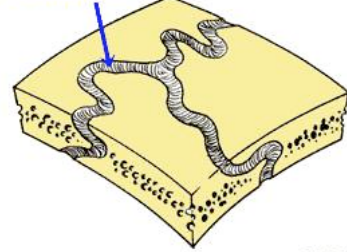

© ROBERTO ANTONIOLI

Sutures

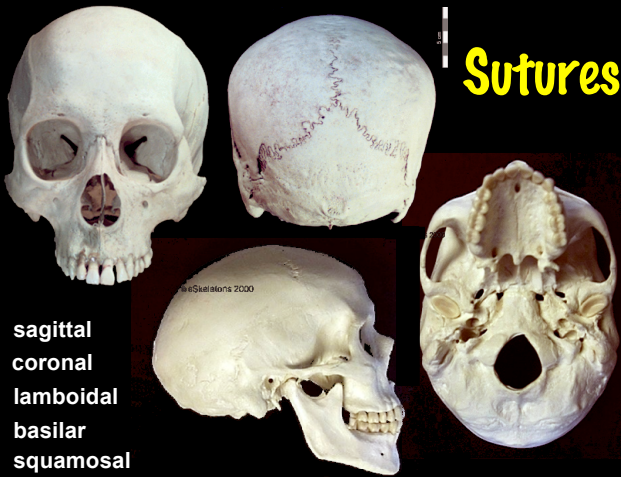

- sagittal
- coronal
- lambdoid
- basilar
- squamosal



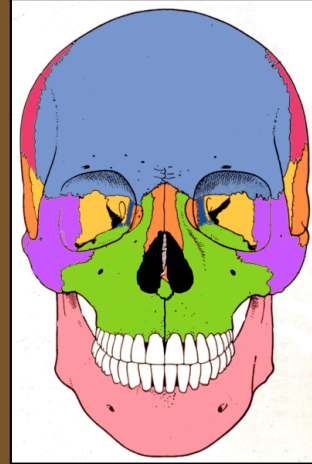

- Xe Frontal Bone
- Xe Nasals
- Xe Maxilla
- Xe Mandible
- Xe Zygomatics
- Xe Sphenoid
- Xe Ethmoid
- Xe Lacrimals

- Xe Parietal
- Xe Temporal
- Xe Maxilla
- Xe Mandible
- Xe Zygomatics
- Xe Sphenoid
- Xe Ethmoid
- Xe Lacrimals
- Xe Occipital



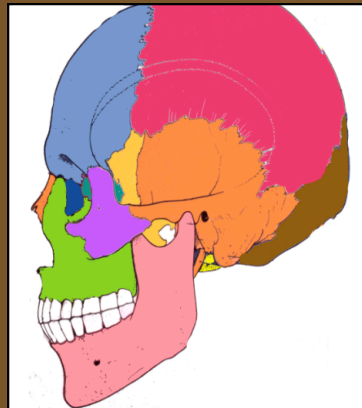

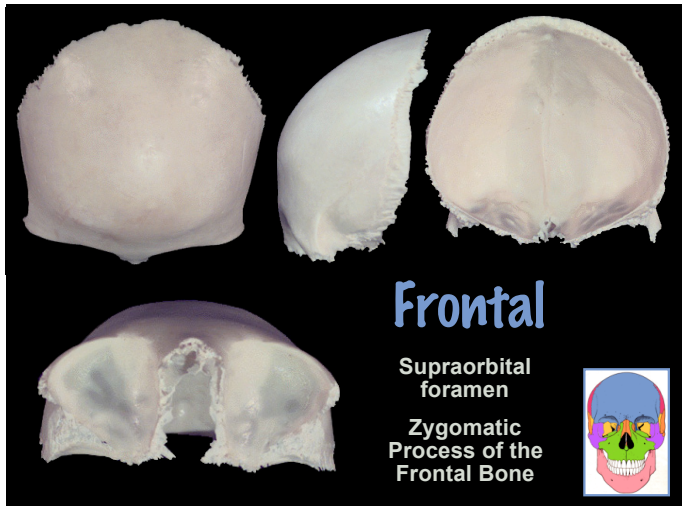

Frontal

- Supraorbital foramen
- Zygomatic Process of the Frontal Bone



